

1791 FUT grafts - 31 year old male - Before Surgery & 8 months Post-op

Before



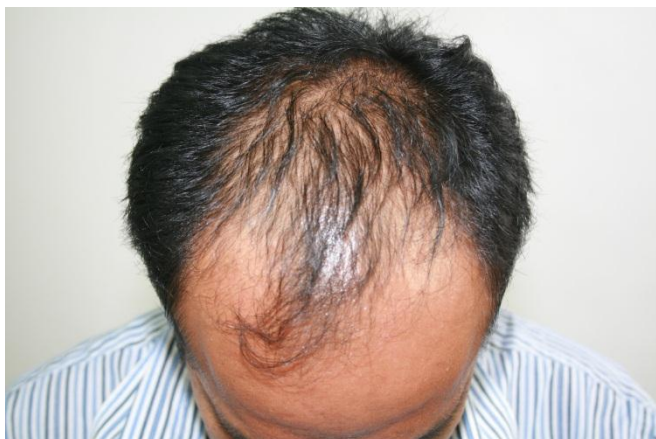

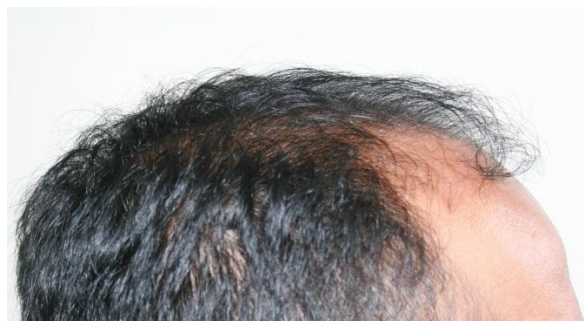

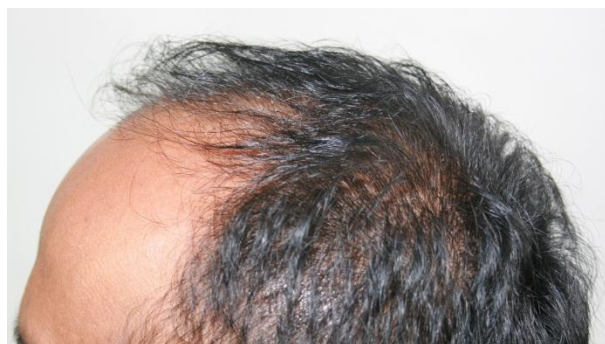

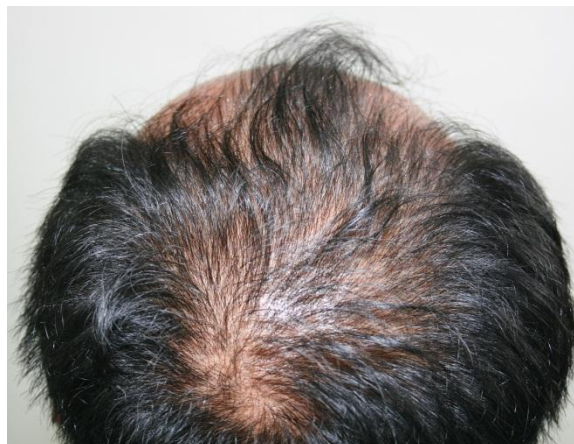

8 months post -op

