

2036 FUT grafts—35 year old male/ frontal corners & crown 1 session

Before



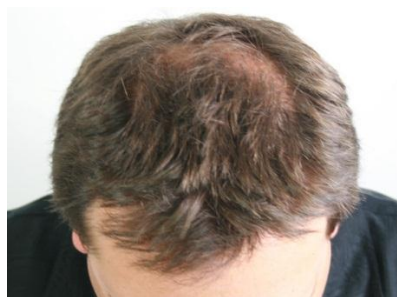

Immediate Post-Op



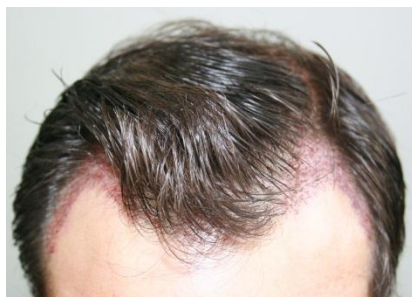

1 year Post-Op

